

A



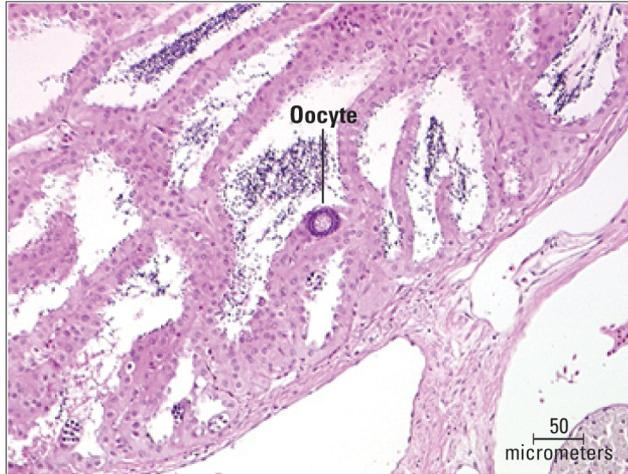

B

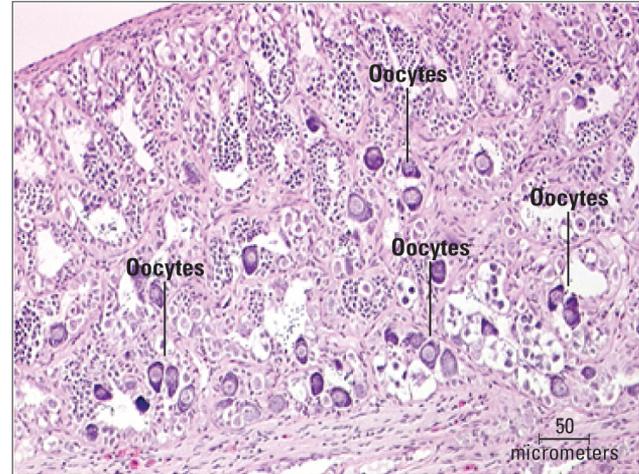

Figure 1. Microscopic appearance of smallmouth bass testes containing (A) a single oocyte (severity rating 1); and (B) multiple oocytes, commonly in clusters (severity rating 4) (modified from Blazer and others, 2007).